

Original Research

Intra- and Interobserver Reliability of Superb Microvascular Imaging (SMI) Doppler for Assessing Placental Microvasculature

Rocio Garcia-Jimenez¹, José Antonio García-Mejido^{1,2,*}, Irene Valero¹,
Ana Fernandez-Palacin³, Carlota Borrero^{1,2}, Jose Antonio Sainz-Bueno^{1,2}¹Department of Obstetrics and Gynecology, Valme University Hospital, 41014 Seville, Spain²Department of Obstetrics and Gynecology, Faculty of Medicine, University of Seville, 41009 Seville, Spain³Biostatistics Unit, Department of Preventive Medicine and Public Health, University of Seville, 41014 Seville, Spain*Correspondence: jgmejido@us.es (José Antonio García-Mejido)

Academic Editor: Valerio Gaetano Vellone

Submitted: 11 March 2022 Revised: 27 April 2022 Accepted: 6 May 2022 Published: 28 July 2022

Abstract

Objective: Superb Microvascular Imaging (SMI) Doppler is a novel technique. We aim to evaluate intra- and interobserver reliability of SMI Doppler for the assessment of normal placental microvasculature. **Materials and Methods:** A prospective observational study was conducted including 11 pregnant patients. Ultrasonography placental assessment was performed on 28-weeks pregnant patients, by two expert examiners using SMI Doppler in one single visit. To evaluate interobserver reliability, the first examiner took measurements using SMI Doppler, followed then by the second examiner. Afterwards, the first examiner performed a second evaluation, in order to assess intraobserver reliability. Intraclass correlation coefficients (ICC) and Cohen's Kappa coefficient, and their 95% confidence intervals, were estimated for quantitative and qualitative parameters, respectively. **Results:** Intraobserver reliability was found to be excellent for all quantitative parameters, with all ICC values above 0.97. For qualitative variables, excellent reliability was obtained for the number of secondary villi, while the number of tertiary villi had an adequate reliability with a Cohen's Kappa coefficient of 0.792 (95% CI 0.38–1.17; $p = 0.007$). Interobserver ICCs ranged from 0.92 to 1.00 for all quantitative parameters, thus finding excellent interobserver reliability for all of them. An excellent reliability was also obtained for the number of secondary villi, while the reliability for the number of tertiary villi was found to be adequate. **Conclusions:** Our findings show that placental microvasculature measurements obtained by a single or two different examiners are reliable and reproducible. The good intra- and interobserver reliability results of SMI Doppler showed in our study stress the value of this technique in the evaluation of placental microvasculature, and thus research in this field is the step forward for the assessment of placental insufficiency.

Keywords: superb microvascular imaging; SMI Doppler; placental microvasculature; reproducibility; reliability

1. Introduction

The placenta is one of the most important human organs, as its correct development is crucial for the sustenance of the pregnancy and a faulty placentation might entail the development of pregnancy complications like intrauterine growth restriction (IUGR), and yet, it remains one of the least understood organs [1]. Currently, evaluation of placental insufficiency is based on the traditional Doppler assessment of the Umbilical Artery (UA), although we know that resistances in the UA begin to increase when at least 70–80% of placental vessels are obliterated [2]. Given the great value of a correct assessment of placental insufficiency, finding techniques to adequately evaluate *in vivo* placental microvasculature has been a topic of research for many years.

Previous research focused on the use of three-dimensional color Doppler (3D-CD) and three-dimensional power Doppler angiography (3D-PDA) for the assessment of placental vasculature. The first results of this kind of research were quite promising, as authors like Konje *et al.* [3] were capable to create an *in vivo* 3-dimensional reconstruc-

tion map of the placenta vasculature. This was followed by various publications, with promising results in the depiction of the vascular branching of the villous tree and its intervillous space, as well as its reproducibility and correlation with biometrical fetal parameters [4,5]. Rizzo *et al.* [6] tried to apply this technique to detect aneuploidies in the first trimester, which turned out unsuccessful, although they described normal vasculature patterns for normal placentas at this stage. The study published by Jones *et al.* [7] showed that 3D-PDA had good intra- and interobserver reliability, with intraclass correlation coefficients (ICC) over 0.90 and 0.60, respectively, although they admit the presence of bias in the evaluation of pregnancies at 20 weeks. Nevertheless, its poor intra- and interobserver reproducibility in third-trimester pregnancies have called into question its clinical role, given that manifestations of placental insufficiencies take place at this stage of pregnancy [8].

Given the recent appearance of superb microvascular imaging (SMI) Doppler, a recently developed technique which uses an advanced algorithm to suppress motion artifacts and signals from overlaying tissue, allowing the cap-



ture of low-velocity blood flow vessels, research in this field has emerged. This novel technique has been applied to research on thyroid and other organs [9], and in recent years several authors have begun to use this technique in the obstetrics field. For instance, Hasegawa *et al.* [10,11] were the first to use this technique to describe a case of placental infarction and later use it to describe placental microvasculature. Other authors like Hata *et al.* [12] have followed through, describing the vascular branching of normal placentas, and the application of SMI Doppler allowed them to clearly visualize up until the tertiary villous vessels, along with the jet flow of the spiral arteries. Other authors also applied in the evaluation of the placentas, documenting their experience with this technique with normal placentas, but also with placental anomalies such as adherent placenta adherent and the presence of chorioangiomas [13]. Still all these previous studies were carried out from a rather qualitative angle.

Sainz *et al.* [14] were the first to describe quantitative objective values of the villous functional unit. They performed a longitudinal study following 26 pregnant women until birth, describing the normal vascular branching process of the placenta throughout the pregnancy, stating that the secondary and tertiary villi were identifiable since the 20th week of pregnancy. They also performed a quantitative analysis of the vascular items of the villous unit, and established references curves for normal pregnancies, thus laying out a potential tool for the assessment of placental microvasculature.

In this study, we aim to take a step further and evaluate intra- and interobserver reliability of SMI Doppler for the assessment of normal placental microvasculature.

2. Materials and Methods

A prospective observational cross-sectional study was carried out including 11 pregnant patients who were recruited from the Protocol for Assistance in Pregnancy and Childbirth at Valme University Hospital.

All included patients were white women, with an uncomplicated singleton 28-weeks pregnancy and a low-risk combined first-trimester screening. All patients underwent spontaneous labor at term. Patients with co-morbidities or development of pregnancy complications were excluded from the study. Epidemiological variables collected were: maternal age; parity; MoM of β -human chorionic gonadotropin (β -hcg) and pregnancy-associated plasma protein A (PAPP-A); body mass index (BMI); newborn weight, length and head circumference; Apgar score at 5 minutes; and cord blood pH.

2.1 Ultrasonography Assessment

Ultrasonography evaluation was performed by two expert examiners in fetal ultrasound (J.A.S. and R.G.J.) from the Obstetrics Department at the Valme University Hospital. Placental ultrasound captures using SMI Doppler

were obtained using a Canon Aplio 500 ultrasound machine (Tokyo, Japan) with a PUT-675 MV-3 probe. First, a conventional ultrasonography assessment was performed, using conventional Color and Spectral Doppler, collecting the following parameters: estimated fetal weight (EFW), EFW percentile, pulsatile index (PI) and peak systolic velocity (PV) of the umbilical artery middle cerebral artery, uterine arteries, and ductus venosus, as well as the cerebroplacental ratio.

Afterwards, we performed the ultrasonography evaluation of the placenta. To this end, the central part of the placenta was located, and then SMI Doppler was applied, following the technique described in our previous study [14]. Quantitative parameters collected were the PI and PV of the basal plate, chorionic plate, and primary, secondary and tertiary villi (Fig. 1). Qualitative parameters collected were the number of secondary and tertiary villi, classified as abundant or sparse depending on whether they occupied more than 50% of the Doppler gate.

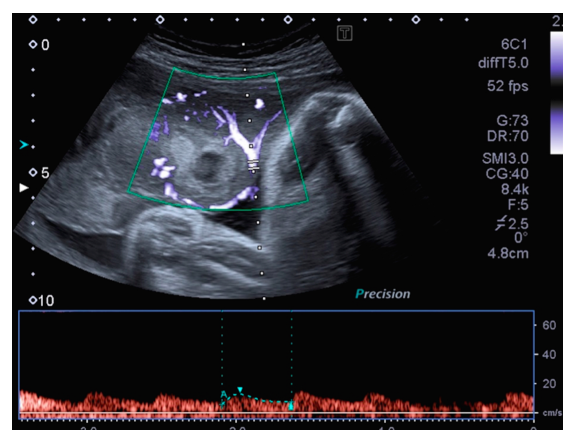

Fig. 1. Caption of SMI Doppler ultrasound assessment of the primary villi in a normal placenta.

All patients were evaluated by the two examiners in one single visit at 28 weeks of gestation. To evaluate interobserver reliability, the first examiner took measurements using SMI Doppler, followed then by the second examiner. Afterwards, the first examiner performed a second evaluation, in order to assess intraobserver reliability. During each evaluation, only one examiner was present in the examination room.

2.2 Histopathologic Examination

After delivery, all placentas were submitted for histopathologic assessment. For this evaluation, at least five full-thickness disk samples were taken for each one, along with samples from the umbilical cord and the membrane roll. To verify the absence of signs of maternal or fetal vascular malperfusion, the analysis was made based on the Amsterdam Placental Workshop Group Consensus Statement [15].

2.3 Statistical Analysis

An IBM SPSS Statistics software version 26 (IBM, Armonk, NY, USA) was used to conduct the statistical analysis. Quantitative variables were described with means and standard deviations, while percentages were used for qualitative. The intra- and interobserver concordance was analyzed using intraclass correlation coefficients (ICC) and their 95% confidence intervals (CI), for quantitative variables. For qualitative variables, Cohen's Kappa concordance coefficients and their 95% CI were used [16]. Reliability values under 0.2 were considered as poor reliability; 0.21–0.40 as fair; 0.41–0.60 as moderate; 0.61–0.80 as adequate; and 0.81–1.00 as excellent reliability. The mean difference between examiners, or biases, was estimated with the Bland-Altman and 95% limits of agreement (LOA) methods [17].

3. Results

A total of 11 patients were included in the study. The mean age of patients were 30.82 years with a standard deviation of 4.8 years, with a 72.7% of nulliparous patients. Mean newborn weight at birth was 3120.9 grams, and mean Apgar score at 5 minutes was 9.55, with a 77.8% rate of cord blood pH above 7.2. The rest of the epidemiological variables assessed are displayed in Table 1.

Table 1. Epidemiological variables.

Variables	Median ± IQR or %
Maternal age	31.5 ± 7
Nulliparous	8 (72.7%)
β-hcg (MoM)	1.2 ± 1.1
PAPP-A (MoM)	1.1 ± 1
BMI	25.6 ± 8.4
Newborn weight	3110 ± 485
Newborn length	49.3 ± 2
Newborn head circumference	33.5 ± 2
Apgar score at 5 minutes	10 ± 1
Cord blood pH > 7.2	7 (77.8%)

BMI, Body mass index; β-hcg, β human chorionic gonadotropin; PAPP-A, pregnancy-associated plasma protein A; MoM, multiple of the median.

In Table 2 the results of the conventional ultrasonography assessment are displayed. Mean EFW of patients was 1198.45 grams, with the mean percentile being 33.55. Mean values of the PI of the umbilical artery and middle cerebral artery were 1.02 and 1.93, respectively. The rest of the Doppler parameters values were normal for the gestational age, as displayed in Table 2.

To evaluate the intraobserver reliability, an expert examiner took measurements of the same patients in two separate occasions. Intraobserver reliability was found to be excellent for all quantitative parameters, with ICCs values

Table 2. Conventional ultrasonography parameters.

Variables	Median ± IQR
EFW	1206 ± 212
EFW percentile	35 ± 29
Mean PI Uterine arteries	0.8 ± 0.4
Mean PV Uterine arteries	63.3 ± 27.8
PI Umbilical artery	0.95 ± 0.34
PV Umbilical artery	39.9 ± 9.6
PI Middle cerebral artery	1.9 ± 0.9
PV Middle cerebral artery	34.3 ± 24.9
Cerebroplacental ratio	1.9 ± 0.66
PI Ductus venous	0.4 ± 0.1
PV Ductus venous	26 ± 15.7

PI, Pulsatile index; PV, Peak systolic velocity.

above 0.97 in all cases (Table 3). For qualitative variables, excellent reliability was obtained for the number of secondary villi, while the number of tertiary villi had an adequate reliability with a Cohen's Kappa coefficient of 0.792 (95% CI 0.38–1.17; $p = 0.007$), as shown in Table 4.

To assess interobserver reliability, measurements of the same patients were taken by two examiners. Interobserver ICCs ranged from 0.92 to 1.00 for all quantitative parameters, thus finding excellent interobserver reliability for all of them, as shown in Table 5. An excellent reliability was also obtained for the number of secondary villi, while the reliability for the number of tertiary villi was found to be adequate (Table 6).

At last, the post-delivery histopathologic examination of the placentas was normal in all cases, without pathologic findings, according to the Amsterdam Placental Workshop Group Consensus Statement [15].

4. Discussion

The placenta possesses the ability to reflect several aspects of fetal development and as such has been defined as the “diary of intrauterine life” [18]. Its distinct vasculature is based in a root-like branching with low velocity flow, with the main functional unit being the villous tree surrounded by the intervillous space. The normal development of this particular vascular pattern is crucial for a proper fetal growth and alterations of this process may alter the consequent results, manifesting in the form of IUGR [19]. Given the importance of this entity, it is fundamental to find an adequate technique to assess the placental microcirculation in pursuit of a proper evaluation and management of cases of placental insufficiency.

In recent years, some authors have begun to apply SMI Doppler in obstetrics to evaluate placental microvasculature proving the potential of this technique in the obstetrics field [10–13]. Although investigation in this field is still scarce, recent studies have been published applying this technique to assess fetal organs [20,21] or placental anomalies such as the placenta accreta spectrum [22,23]. With regard to pla-

Table 3. Intraobserver correlation of quantitative variables.

Variables	Examiner 1	Examiner 1	ICC	95% CI	<i>p</i>
	1st measures	2nd measures			
PI Basal plate	0.37 ± 0.36	0.30 ± 0.34	0.97	0.90–0.99	<0.005
PV Basal plate	17.50 ± 16.40	18.00 ± 15.00	1.00	0.99–1.00	<0.005
PI Chorionic plate	0.55 ± 0.55	0.55 ± 0.50	0.99	0.96–0.99	<0.005
PV Chorionic plate	15.60 ± 7.00	16.00 ± 7.00	0.99	0.99–1.00	<0.005
PI Primary villi	0.75 ± 0.45	0.75 ± 0.44	0.98	0.94–1.00	<0.005
PV Primary villi	12.10 ± 4.80	12.10 ± 4.80	0.99	0.99–1.00	<0.005
PI Secondary villi	0.62 ± 0.57	0.90 ± 0.57	0.99	0.97–1.00	<0.005
PV Secondary villi	9.30 ± 2.60	9.30 ± 2.60	0.99	0.99–1.00	<0.005
PI Tertiary villi	0.87 ± 0.72	0.87 ± 0.80	0.99	0.98–0.99	<0.005
PV Tertiary villi	5.80 ± 3.70	5.80 ± 3.80	0.99	0.99–1.00	<0.005

PI, Pulsatile index; PV, Peak systolic velocity; ICC, Intraclass correlation; κ , Cohen's Kappa coefficient; CI, Confidence interval.

Table 4. Intraobserver correlation of qualitative variables.

Variables	Examiner 1	Examiner 1	κ	95% CI	<i>p</i>
	1st measures	2nd measures			
Abundant secondary villi	9/11 (81.8%)	9/11 (81.8%)	1.00	1.00–1.00	0.001
Abundant tertiary villi	3/11 (27.3%)	4/11 (36.4%)	0.792	0.38–1.17	0.007

Table 5. Interobserver correlation of quantitative variables.

Variables	Examiner 1	Examiner 2	ICC	95% CI	<i>p</i>
PI Basal plate	0.37 ± 0.36	0.30 ± 0.24	0.92	0.74–0.98	<0.005
PV Basal plate	17.50 ± 16.40	18.00 ± 15.80	1.00	0.99–1.00	<0.005
PI Chorionic plate	0.55 ± 0.55	0.55 ± 0.55	0.96	0.87–0.99	<0.005
PV Chorionic plate	15.60 ± 7.00	15.90 ± 7.00	0.97	0.92–0.99	<0.005
PI Primary villi	0.75 ± 0.45	0.57 ± 0.44	0.93	0.75–0.98	<0.005
PV Primary villi	12.10 ± 4.80	12.10 ± 4.50	0.99	0.97–0.99	<0.005
PI Secondary villi	0.62 ± 0.57	0.90 ± 0.65	0.98	0.90–0.99	<0.005
PV Secondary villi	9.30 ± 2.60	9.30 ± 3.20	0.99	0.96–1.00	<0.005
PI Tertiary villi	0.87 ± 0.72	0.87 ± 0.74	0.99	0.98–1.00	<0.005
PV Tertiary villi	5.80 ± 3.70	6.00 ± 3.60	0.99	0.98–1.00	<0.005

PI, Pulsatile index; PV, Peak systolic velocity; ICC, Intraclass correlation; κ , Cohen's Kappa coefficient; CI, Confidence interval.

Table 6. Interobserver correlation of qualitative variables.

Variables	Examiner 1	Examiner 2	κ	95% CI	<i>p</i>
Abundant secondary villi	9/11 (81.8%)	9/11 (81.8%)	1.00	1.00–1.00	0.001
Abundant tertiary villi	3/11 (27.3%)	4/11 (36.4%)	0.79	0.38–1.17	0.007

central vasculature, hitherto most studies have focused on describing the observations made by explores, but it was not until the study made by our group, that objective quantitative values were described for normal placentas. This provided a basis for research in this field, and thus SMI Doppler proved to be a valid technique to evaluate placental microvasculature throughout pregnancy, with normal references curves having been described for quantitative parameters [14].

Furthermore, SMI Doppler has been found to be more effective than conventional Doppler in the depiction of the villous tree, detecting with more precision the vessels of the functional unit [24]. In the study made by Sun *et al.* [24] SMI Doppler detected significantly a greater number of vessels per unit than color Doppler flow imaging (CDFI) (0.26/cm² vs 0.05/cm², $p < 0.001$) with a rich branching depiction, while CDFI showed only thicker vessels with less branching. Moreover, pulsatile and resistance index were higher when using SMI Doppler. These results might indi-

cate that, whereas the wall-filter threshold of CDFI might cause a loss of information, SMI Doppler's algorithm allows for a more precise identification of the low velocity blood flows of the placenta.

In this study, we intended to take a step further and evaluate the reliability of SMI Doppler for the assessment of placental microvasculature. Our findings have shown that SMI Doppler has excellent intra- and interobserver reliability values in the assessment of placental microvasculature, except for the number of tertiary villi which had adequate reliability in both intra- and interobserver analysis. All quantitative variables, along with the number of secondary villi, showed excellent reliability values, with ICCs and Cohen's Kappa values above 0.92. The reliability values for the number of tertiary villi, albeit adequate, was lower than for the rest of the parameters (0.792). This might be due to their small size which might cause some difficulty in their visualization and counting. Nevertheless, these results contrast with the reliability results of 3D-PDA and 3D-CD, which showed limited results in the third trimester of pregnancy [7,8]. All patients included in our study were at their 28th week of gestation, which is especially relevant given that it is at this stage of pregnancy that manifestations of IUGR begin to appear.

Given potential of this technique to evaluate placental function, some authors have begun to research its application to evaluate placental insufficiency, like Hata *et al.* [25] which first described their experience in a case of a thick placenta with IUGR. In our previous study, we described a series of cases of normal pregnancies, as well as cases of placental insufficiency such as small for gestational age, late IUGR and early IUGR. The results showed lower values for most quantitative parameters in relation to reference curves developed by our group, especially in cases of early on-set IUGR cases. There was also a marked decrease of vascular branching of the villous tree, with scarce secondary and tertiary villi. Although the conclusions made are to be taken cautiously, the results of this study were promising [26]. A recent study made by Furuya *et al.* [27] evaluated the accuracy of SMI Doppler to properly visualize placental pathologic findings. They found that the highest accuracy was for the detection of placental infarction in cases of IUGR, with a positive predictive value of 100% and sensitivity of 89% (area under the curve of 0.945). This reinforces the potential of this tool for the assessment of placental insufficiency.

To date there are not studies regarding the reproducibility of SMI Doppler in this field, and we consider this to be one of the strengths of our study. Nonetheless, there are limitations of our study, with the small sample size being one of them, along with the fact that the examination was made in a single visit, which might have affected the intraobserver reliability. Future research should investigate if this reproducibility and accuracy values remains the same in pathologic pregnancies like fetal growth restriction

or placental infarction, as well as with more than two examiners. Despite all, ours remains the only study to assess the reproducibility of SMI-Doppler to assess placental microvasculature.

Although the usefulness of SMI Doppler for the assessment of normal placental microvasculature has been broadly endorsed, specific studies are needed for the application of this technique to placental insufficiency which might allow to improve management of these complex cases.

5. Conclusions

Our findings show that placental microvasculature measurements obtained by a single or two different examiners are reliable and reproducible in the third trimester of pregnancy. The good intra- and interobserver reliability results of SMI Doppler showed in our study stress the value of this technique in the evaluation of placental microvasculature, and thus research in this field is the step forward for the assessment of placental insufficiency.

Author Contributions

JASB designed the research study. CB, IV and RGJ performed the research. AFP and RGJ analyzed the data. RGJ and JAGM wrote the manuscript. All authors contributed to editorial changes in the manuscript. All authors read and approved the final manuscript.

Ethics Approval and Consent to Participate

Ethical approval was given by the Biomedical Ethics Committee of Valme University Hospital (1001-N-18). Informed consent was obtained from all patients to participate in the study.

Acknowledgment

Thanks to all the peer reviewers for their opinions and suggestions.

Funding

This research received no external funding.

Conflict of Interest

The authors declare no conflict of interest. JAGM is serving as one of the Guest editors of this journal. We declare that JAGM had no involvement in the peer review of this article and has no access to information regarding its peer review. Full responsibility for the editorial process for this article was delegated to VGV.

References

- [1] Guttmacher AE, Maddox YT, Spong CY. The Human Placenta Project: Placental structure, development, and function in real time. *Placenta*. 2014; 35: 303–304.

- [2] Gude NM, Roberts CT, Kalionis B, King RG. Growth and function of the normal human placenta. *Thrombosis Research*. 2004; 114: 397–407.
- [3] Konje JC, Huppertz B, Bell SC, Taylor DJ, Kaufmann P. 3-dimensional colour power angiography for staging human placental development. *Lancet*. 2003; 362: 1199–1201.
- [4] Mercé LT, Barco MJ, Bau S. Reproducibility of the study of placental vascularization by three-dimensional power Doppler. *Journal of Perinatal Medicine*. 2004; 32: 228–233.
- [5] Campbell S. Placental vasculature as visualized by 3D power Doppler angiography and 3D color Doppler imaging. *Ultrasound in Obstetrics and Gynecology*. 2007; 30: 917–920.
- [6] Rizzo G, Capponi A, Cavicchioni O, Vendola M, Arduini D. Placental vascularization measured by three-dimensional power Doppler ultrasound at 11 to 13 + 6 weeks' gestation in normal and aneuploid fetuses. *Ultrasound in Obstetrics and Gynecology*. 2007; 30: 259–262.
- [7] Jones NW, Raine-Fenning NJ, Mousa HA, Bradley E, Bugg GJ. Evaluating the Intra- and Interobserver Reliability of Three-Dimensional Ultrasound and Power Doppler Angiography (3D-PDA) for Assessment of Placental Volume and Vascularity in the second Trimester of Pregnancy. *Ultrasound in Medicine and Biology*. 2011; 37: 376–385.
- [8] Martins WP, Lima JC, Welsh AW, Araujo E, Miyague AH, Filho FM, *et al.* Three-dimensional Doppler evaluation of single spherical samples from the placenta: intra- and interobserver reliability. *Ultrasound in Obstetrics and Gynecology*. 2012; 40: 200–206.
- [9] Machado P, Segal S, Lyshchik A, Forsberg F. A Novel Microvascular Flow Technique. *Ultrasound Quarterly*. 2016; 32: 67–74.
- [10] Hasegawa J, Suzuki N. SMI for imaging of placental infarction. *Placenta*. 2016; 47: 96–98.
- [11] Hasegawa J, Yamada H, Kawasaki E, Matsumoto T, Takahashi S, Suzuki N. Application of superb micro-vascular imaging (SMI) in obstetrics. *The Journal of Maternal-Fetal and Neonatal Medicine*. 2017; 31: 261–263.
- [12] Hata T, Mori N, AboEllail MAM, Ito M, Nitta E, Miyake T, *et al.* Advances in Color Doppler in Obstetrics. *Journal of South Asian Federation of Obstetrics and Gynaecology*. 2019; 11: 1–12.
- [13] Mack LM, Mastrobattista JM, Gandhi R, Castro EC, Burgess APH, Lee W. Characterization of Placental Microvasculature Using Superb Microvascular Imaging. *Journal of Ultrasound in Medicine*. 2019; 38: 2485–2491.
- [14] Sainz JA, Carrera J, Borrero C, García-Mejido JA, Fernández-Palacín A, Robles A, *et al.* Study of the Development of Placental Microvasculature by Doppler SMI (Superb Microvascular Imaging): a Reality Today. *Ultrasound in Medicine and Biology*. 2020; 46: 3257–3267.
- [15] Khong TY, Mooney EE, Ariel I, Balmus NCM, Boyd TK, Brundler M, *et al.* Sampling and Definitions of Placental Lesions: Amsterdam Placental Workshop Group Consensus Statement. *Archives of Pathology and Laboratory Medicine*. 2016; 140: 698–713.
- [16] Bartko JJ. The interclass correlation coefficient a measure of reliability. *Psychological Reports*. 1966; 19: 3–11.
- [17] Martin Bland J, Altman D. Statistical methods for assessing agreement between two methods of clinical measurement. *The Lancet*. 1986; 1: 307–310.
- [18] Redline RW. Placental Pathology: a Systematic Approach with Clinical Correlations. *Placenta*. 2008; 29: S86–S91.
- [19] Figueras F, Gratacos E. An integrated approach to fetal growth restriction. *Best Practice and Research Clinical Obstetrics and Gynaecology*. 2017; 38: 48–58.
- [20] Hata T, Mori N, AboEllail MAM, Nitta E, Miyake T, Kanenishi K. SMI with Doppler Luminance in Obstetrics. *Donald School Journal of Ultrasound in Obstetrics and Gynecology*. 2019; 13: 69–77.
- [21] Jabak S, Vigneswaran TV, Charakida M, Kasapoglu T, Cruz JJ, Simpson JM, *et al.* Initial Experience of Superb Microvascular Imaging for Key Cardiac Views in Foetal Assessment before 15 Weeks Gestation. *Fetal Diagnosis and Therapy*. 2020; 47: 268–276.
- [22] Hasegawa J, Kurasaki A, Hata T, Homma C, Miura A, Kondo H, *et al.* Diagnosis of placenta accreta spectrum using ultra-high-frequency probe and Superb Microvascular Imaging. *Ultrasound in Obstetrics and Gynecology*. 2019; 54: 705–707.
- [23] Horinouchi T, Yoshizato T, Kojiro-Sanada S, Kozuma Y, Yokomine M, Ushijima K. Missing decidual Doppler signals as a new diagnostic criterion for placenta accreta spectrum: a case described using superb microvascular imaging. *Journal of Obstetrics and Gynaecology Research*. 2021; 47: 411–415.
- [24] Sun L, Li N, Jia L, Zhang C, Wang S, Jiao R, *et al.* Comparison of Superb Microvascular Imaging and Conventional Doppler Imaging Techniques for evaluating placenta microcirculation: a prospective study. *Medical Science Monitor*. 2020; 26: e926215.
- [25] Hata T, Kanenishi K, Yamamoto K, AboEllail MAM, Mashima M, Mori N. Microvascular imaging of thick placenta with fetal growth restriction. *Ultrasound in Obstetrics and Gynecology*. 2018; 51: 837–839.
- [26] García-Jiménez R, Arroyo E, Borrero C, García-Mejido JA, Sosa F, Fernández-Palacín A, *et al.* Evaluation of Placental Micro-vascularization by Superb Micro-vascular Imaging Doppler in Cases of Intra-uterine Growth Restriction: a first Step. *Ultrasound in Medicine and Biology*. 2021; 47: 1631–1636.
- [27] Furuya N, Hasegawa J, Doi M, Koike J, Suzuki N. Accuracy of Prenatal Ultrasound in Evaluating Placental Pathology Using Superb Microvascular Imaging: a Prospective Observation Study. *Ultrasound in Medicine and Biology*. 2022; 48: 27–34.